Semicircular duct, human. HX-E.



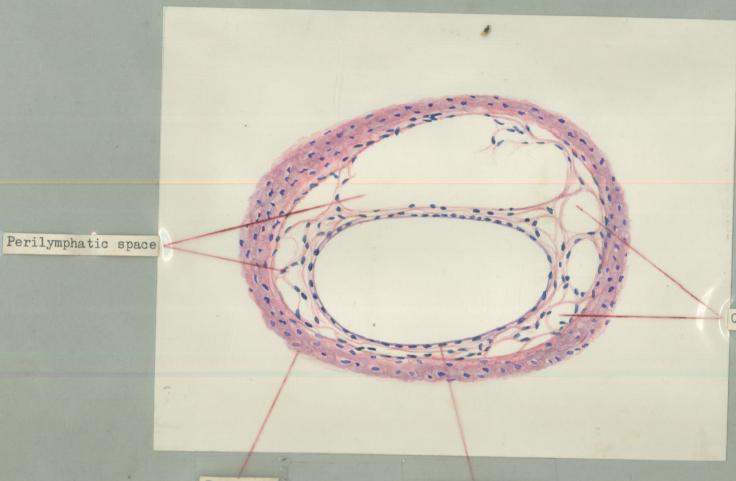

Connective tissue trabeculae

Bony wall

Semicircular duct

半規管 (人) HX-E 染色 × 100