

NUM-Lp002-234

Upper eyelid, human, HX-E.(Sagittal section)

Hair follicles

Arcus palpebralis superior

M. orbicularis oculi



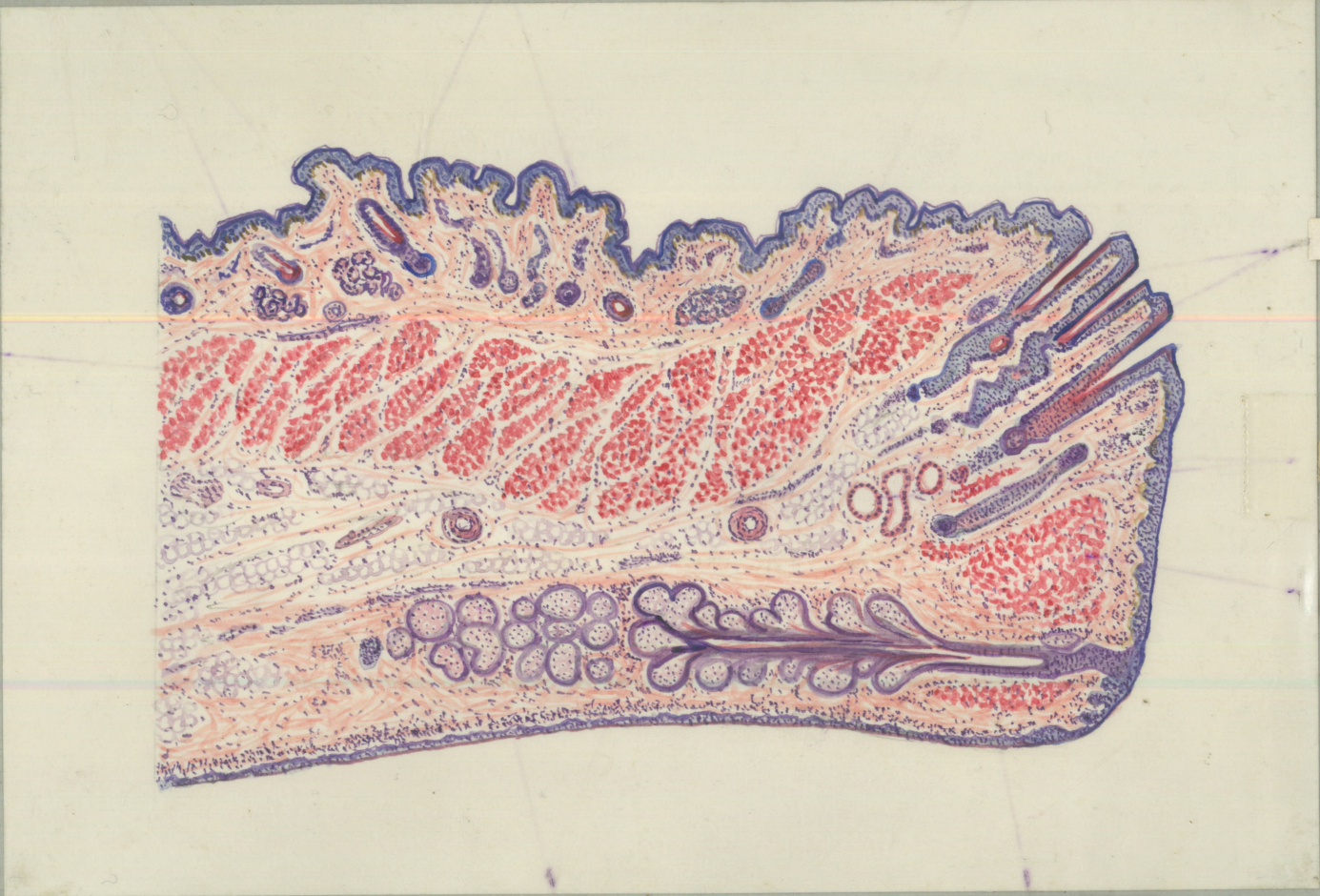

Cilia

Sweat glands

M. ciliaris

Excretory duct

上眼瞼(矢狀斷)(人) HX-E染色 x40 2