NUM-Lp002-228

Olfactory mucous membrane, human, HX-E.

Olfactory epithelium



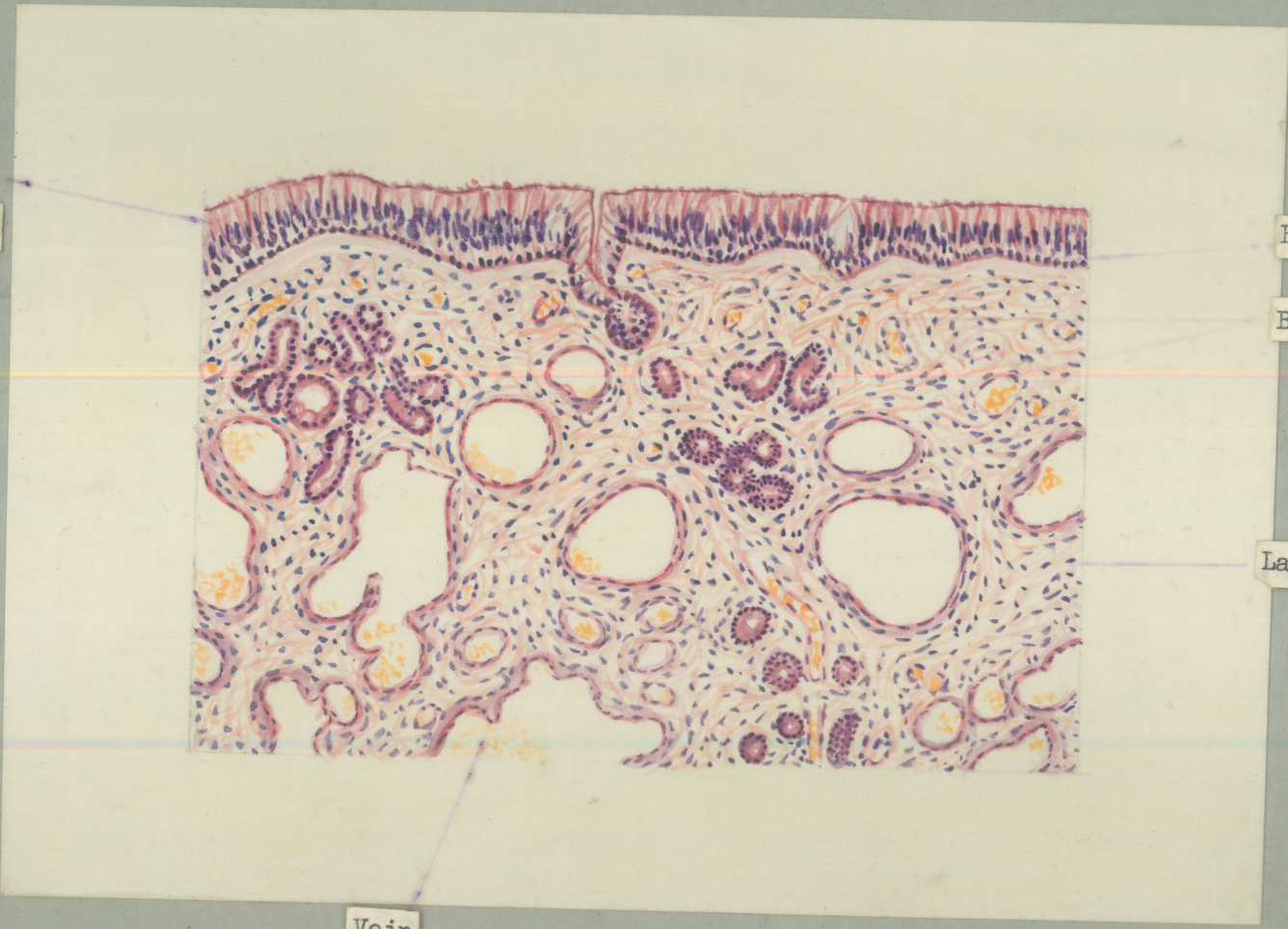

Basement membrane

Blood capillaries

Lamina propria mucosae

Vein

鼻腔嗅部粘膜 (人) HX-E 染色 x 80 8