

NUM-Lp002-227

Lacrimal sac, hu

Pseudstratified columnar epithelium

Tubulo-acinous glands



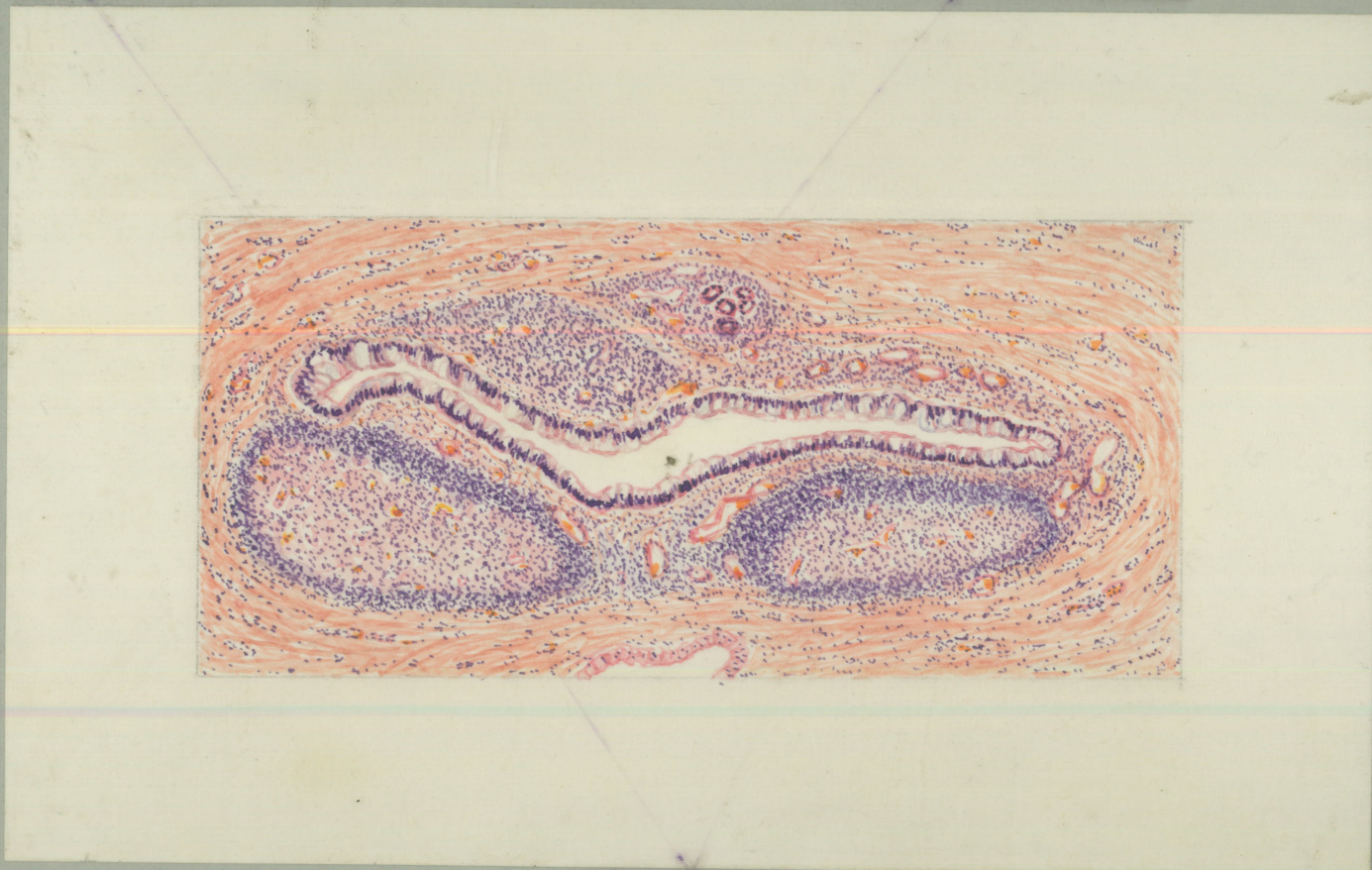

Lymph nodules

淚囊 (人) HX-E 染色 x30



6